



Case Report

Molar cesarean scar ectopic pregnancy: Report of 2 cases with review of literature

Sedigheh Hosseinimousa¹ M.D., Saymaz Navaei² M.D., Marzieh Talebian³ M.D.

¹Department of Obstetrics and Gynecology and Reproductive, Tehran University of Medical Sciences, Shariati Hospital, Tehran, Iran.

Corresponding Author:

Marzieh Talebian; Shahid Beheshti Hospital, Qotb-e Ravandi Blvd., Kashan, Iran. **Post Code:** 8715988111 **Tel:** (+98) 9364291518

Email:

talebianm861@gmail.com

ORCID:

https://orcid.org/0000-0002-0128-9139

Received: 14 January 2023 Revised: 22 July 2023 Accepted: 13 January 2024

Production and Hosting by Knowledge E

© Hosseinimousa et al. This article is distributed under the terms of the Creative Commons Attribution License.

which permits unrestricted use and redistribution provided that the original author and source are credited.

Editor-in-Chief:
Aflatoonian Abbas M.D.

Abstract

Background: The occurrence of hydatidiform mole at the cesarean scar site is a rare problem. Few cases have been reported, thus there is not enough information for accurate diagnosis and management of this event.

Case Presentation: Herein, we present 2 cases of an invasive hydatidiform mole embedded in cesarean scar tissue, one presented with occasional hypogastric pain and nausea and another with spotting both with a history of cesarean section. Transvaginal ultrasonography and a considerably high titer of beta-human chorionic gonadotropin blood test suggested the existence of molar pregnancy on the cesarean scar, which was confirmed through histological assessment. In the first case, evacuation of molar pregnancy followed by scar resection at the cesarean scar site led to successful fertility preservation management.

Conclusion: The presence of abdominal pain and unexplained bleeding in a pregnant woman without gestational sac in ultrasonography, strongly suggests ectopic pregnancy. The process of diagnosis should be followed by definitive diagnostic evaluation, including beta-human chorionic gonadotropin titer measurement, ultrasonographic assessment (2 and 3-dimensional), magnetic resonance imaging, diagnostic laparoscopy, and finally biopsy of the lesion.

Key words: Cesarean scar pregnancy, Ectopic pregnancy, Hydatidiform mole, Molar pregnancy.



²Tehran University of Medical Sciences, Shariati Hospital, Tehran, Iran.

³Department of Obstetrics and Gynecology, Kashan University of Medical Sciences, Shahid Beheshti Hospital, Kashan, Iran.

1. Introduction

Gestational trophoblastic diseases contain 2 benign and 5 malignant varieties (including the atypical placental site nodule) (1). The occurrence of hydatidiform mole at the cesarean scar site is a very rare feature; thus, information about the diagnosis and optimal management of cesarean scar molar pregnancy is limited. Early detection may lead to better control of serious consequences such as life-threatening hemorrhage, uterine rupture, and hysterectomy. In pathological assessment, a hydatidiform mole is commonly identified as a hyperplastic placental villous trophoblast cell with interstitial edema, forming blisters of different sizes (2). Although transvaginal ultrasonography can detect hydatidiform mole with an accuracy of 90-95%, the placental trophoblastic tumors present with low specificity ultrasonographic manifestations (3). Color Doppler ultrasound also displays abundant blood flow signals and a low resistance blood flow spectrum. Along with ultrasonic and histological evaluations beta-human

chorionic gonadotropin (β -HCG) blood test titer of more than 100,000 IU/L is a major sign of trophoblastic involvement (4). Different treatments are offered for this complication, depending on the clinical condition and the severity and extent of the lesion. However, in many cases, due to the likelihood of severe hemorrhage or uterine rupture, cervical dilation, and curettage, laparoscopic or open lesion resection, and even hysterectomy should be considered as the main approach (1). Because of few current evidences about the disease and the importance of its correct diagnosis, we are presenting 2 cases of molar pregnancy at the site of cesarean scar.

We performed a comprehensive search through databases containing PubMed and Google Scholar using the above strategy. 23 articles were assessed for eligibility and 6 articles were excluded after review (because they were irrelevant, neither case reports nor full text were available). 14 full-text articles were included and 2 article abstract posters, in total 16 cases remained (Figure 1).

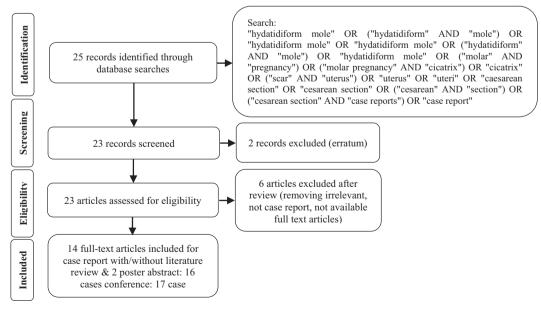

Figure 1. Flow diagram of the screening process.

2. Case Presentations

This study is a report about 2 cases referred to Shariati hospital, Tehran, Iran.

2.1. Case 1

The first presented case was a 34-yr-old pregnant woman with hypogastric pain and nausea during last week, which intensified in recent days, with tenderness in deep touch of hypogastric region, and a history of cesarean section 4 yr ago. Transvaginal ultrasonography showed that uterine size was 53×10 mm (Figure 2), the endometrium was thin including abundant cystic areas with increased vascularity, especially around a hyperechoic area in the site of cesarean section scar with a diameter of 40×50 mm. In the color Doppler examination, uterine artery peak systolic velocity was measured at 100 cm/s. The revealed mass favored diagnosing molar debris or pregnancy in the site of cesarean section in the uterus with bulging in the bladder.

The thickness of the myometrium in the area of the cesarean section was reduced to a maximum of 3 mm. In the initial laboratory assessment, the β -HCG titer was 27633 IU/L, and the thyroid stimulating hormone was 3.5 mg/dl. In this regard, suction of molar pregnancy was performed. The patient underwent laparotomy, and a 4 cm mass was removed from the previous cesarean section scar (Figure 3). The pathology report demonstrated the molar villi were in close contact with the myometrium and adjacent to the serosal layer, suggesting an invasive mole (Figure 4). Postoperatively, the β -HCG blood titer was significantly reduced to 1353 mIU/ml.

2.2. Case 2

The second case was a 40-yr-old pregnant woman with spotting during the last month. The estimated gestational age according to the last menstrual period was 8 wk. She had 2 previous

cesarean sections at 18 and 9 yr ago. In the physical examination, the cervix was normal. The initial β -HCG titer was 225000 IU/L, and TSH was 1.2 mg/dl.

Transvaginal ultrasonography showed the uterine with a size of 58×114 mm, a heterogeneous thick area sized 59×74 mm with cystic formation and uterine artery systolic peak velocity was 20 cm/s through the Doppler assessment (Figure 5). Observed signs led to the detection of ectopic molar pregnancy on the past caesarian section scar. Hysterectomy and other treatment alternatives, risks, and benefits were discussed; then the patient preferred suction and hysterotomy. She underwent suction, and the pregnancy tissue was evacuated. However, because of severe hemorrhage, immediate laparotomy was performed, and resection of the cesarean scar tissue was done, so bleeding was controlled successfully.

Through the histological assessment (Figure 6), some chorionic villi with abnormal morphology were revealed in direct contact with myometrial smooth muscle fibers, suggesting an invasive hydatidiform mole. According to molar pregnancy follow-up protocols, $\beta\text{-HCG}$ titerage was performed weekly and $\beta\text{-HCG}$ titer decreased to 400 IU/L after 2 months. However, after that $\beta\text{-HCG}$ titer increased to 1200 IU/L; therefore, hysterectomy had to be performed. $\beta\text{-HCG}$ titer decreased to 300 IU/L with no changes after that; therefore, 3 courses of chemotherapy with methotrexate were performed. Follow-up was continued and $\beta\text{-HCG}$ titer decreased to 0 IU/L.

2.3. Ethical considerations

Patients gave informed written consent for writing and publishing this case report. Research Ethics Committees of Shariati hospital, Tehran, Iran has approved the study (Code: IR.TUMS.SHARIATI.REC.1402.116).

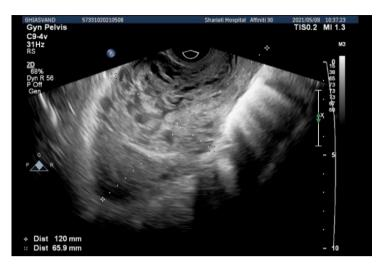

Figure 2. Transvaginal ultrasonography (uterine size = 65×120 mm, thin endometrium included abundant cystic areas with increased vascularity around a hyperechoic area in the site of scar).

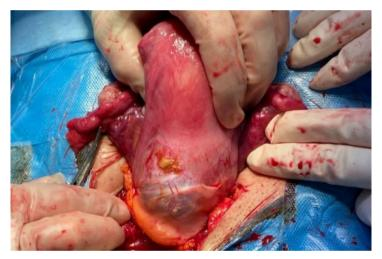

Figure 3. Hydatidiform mole on the cesarean scar.

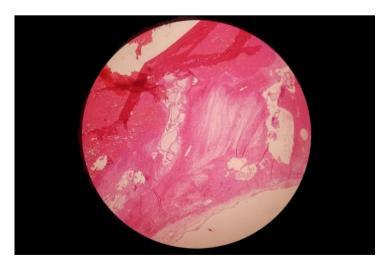

Figure 4. Molar villi in direct contact with myometrium and adjacent to the serosal layer suggesting invasive mole.

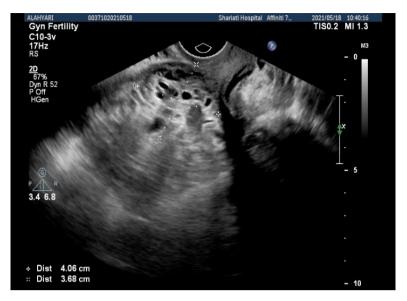

Figure 5. Transvaginal ultrasonography (a heterogeneous thick area containing cystic changes with a size of 59 × 74 mm).

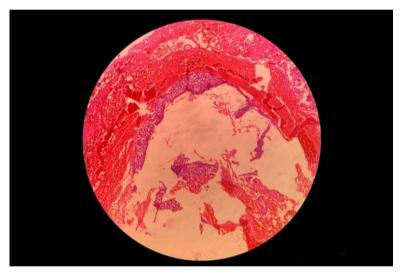

Figure 6. Chorionic villi with abnormal morphology in direct contact with myometrial smooth muscle fiber.

3. Discussion

The incidence of molar pregnancy is 0.6–8 per 1000 pregnancies (5). Cesarean scar ectopic pregnancy is the rarest feature of ectopic pregnancy and its occurrence rate is between 1:1800 and 1:2216 of pregnancies (1, 6). Therefore, the combined incidence rate is extremely low, with no clear diagnostic or therapeutic approaches. In the last decade, short and long-term complications in mothers and neonates have increased along with the rise of cesarean section (7). Presentations of cesarean scar molar pregnancy are vaginal

bleeding, nausea, abdominal pain, and persistent spotting after uterine evacuation (8). Molar pregnancy in the scar of the uterus may have serious complications such as severe hemorrhage and uterine perforation because of the thin myometrium at the site of the scar (9). As the first step in dealing with a suspected case of such complication, special attention should be paid to the ultrasonic diagnostic criteria, including the evidence of "snowflake" and "honeycomb" mixed echoic lesions with high blood supply, presenting "lake" and "dry branch" manifestations in the clinical background with no evidence of

uterine or cervical pregnancy, and presenting a defect frequently in the myometrium between the pregnancy sac and the bladder (10). Recent evidence obtained has shown the importance of other diagnostic imaging methods, such as magnetic resonance imaging (MRI). In this regard, using MRI is recommended to clarify the diagnosis of a highly suspected scar pregnancy with abundant blood flow signals indicated by ultrasound. In these cases, MRI shows molar tissue-like tiny cystic lesions, dense enhancement, and intra-tumoral hyper vascularity (3).

Since 2006, 16 cases of hydatidiform mole at the site of cesarean scar have been reported with different presentations, diagnostic methods, and approaches to management. The range of maternal age was 28 to 44 yr. The most common symptom was abnormal vaginal bleeding (13 out of the 17 cases, 76%), other symptoms were lower abdominal pain (7 out of 17, 41%), persistent bleeding after miscarriage (2 out of 17, 11%), without symptom (2 out of 17, 11%), and nausea and unresolving symptoms of pregnancy following a miscarriage. Transvaginal ultrasound and β -HCG titerage are the 2 main methods for diagnosis,

and recently MRI has been used to confirm the diagnosis. Treatments varied in different cases, including dilation and curettage, ultrasound-guided surgical evacuation (with or without uterine arterial embolization before the procedure), laparotomy and resection of the mass and uterine repair, recent total laparoscopic management with resection of the mass and uterine repair, and robotic-assisted laparoscopic hysterectomy. Also, chemotherapy with methotrexate and in one case with Etoposide, Methotrexate, Actinomycin D/ Etoposide, Cisplatin were needed (1, 2, 5, 8–20).

A summary of the case reports of molar cesarean scar ectopic pregnancy is shown in table I. Based on the findings in our cases as well as a review of the previously described cases, the presence of abdominal pain and unexplained vaginal bleeding in a pregnant woman with no evidence of a pregnancy sac in ultrasonography and a positive history of cesarean section could be strongly suggestive of cesarean scar ectopic pregnancy. Subsequent diagnostic measures confirming the diagnosis, include titerage of blood β -HCG, ultrasonography, and MRI. Early diagnosis is critical to reduce morbidity.

Table I. Summary of case reports of molar cesarean scar ectopic pregnancy (2006–2023)

Author, year (Ref)	Age (yr)	Presentation	HCG titer (IU/L)	Diagnostic method	Treatment
Wu et al., 2006 (11)	31	Persistent vaginal spotting	61798	Ultrasound, pathology	Dilation and curettage
Potdar et al., 2010 (12)	40	Without symptom	106500	Ultrasound, pathology	-
Jin et al., 2011 (10)	44	Vaginal bleeding, lower abdominal pain	94724	Ultrasound, pathology	Suction curettage
Biswas <i>et al.</i> , 2016 (8)	31	Persistent nausea	15000	Ultrasound, MRI, pathology	Dilation and curettage, then MTX (8 cycles) due to PTD
Vimercati <i>et al.</i> , 2016 (13)	34	Abdominal pain and vaginal bleeding	51547	2D and 3D ultrasound, pathology	Intra gestational sac KCL, local and systemic MTX, resection of the uterine
Polat e <i>t al.</i> , 2017 (14)	42	Vaginal bleeding	197525	Ultrasound, pathology	Suction-curettage then multiple dose systemic MTX due to PTD

Table I. Continued

Author, year (Ref)	Age (yr)	Presentation	HCG titer (IU/L)	Diagnostic method	Treatment
Dağdeviren <i>et al</i> ., 2017 (15)	34	No symptoms at 5 wk	59705	Ultrasound, pathology	Wedge resection
Ling et al., 2018 (1)	28	Abdominal pain, amenorrhea (48 days), then vaginal bleeding	7894	Ultrasound, MRI, pathology	Uterine arterial embolization, suction evacuation
Liu et al., 2020 (16)	35	Irregular vaginal bleeding > 1 month	193079	Ultrasound, pathology	Bilateral uterine artery embolization and suction evacuation and infusion of 80 mg MTX Intraoperative
Jiang e <i>t al</i> ., 2020 (17)	35	Vaginal bleeding	1515540	Ultrasound, MRI, pathology	Suction evacuation, uterine arterial embolization, chemotherapy
Zhou et al., 2020 (2)	32	Amenorrhea for 2 months and vaginal bleeding for 15 days	> 225,000	Ultrasound, MRI, diagnostic hysteroscopy	7 rounds of EMA and EP chemotherapy, laparoscopic total hysterectomy BSO, postoperative EMA and EP
El Miski e <i>t al.</i> , 2021 (9)	30	Acute pelvic pain from 4 hr with 9 wk amenorrhea, severe hemoperitoneum, uterine perforation	Not written	Ultrasound, pathology	Removal of products of conception, uterine repaired
Cain <i>et al.</i> , 2022 (18)	38	Vaginal bleeding and abdominal pain	Not written	Ultrasound, MRI	Robotic-assisted laparoscopic hysterectomy
Kriplani et al., 2022 (19)	_	Vaginal bleeding > 1 month	Not written in video article	Did not written in the video article	Medical management failed then total laparoscopic excision
Hfaiedh <i>et al.</i> , 2023 (20)	43	Persistent bleeding after spontaneous miscarriage	80600	Ultrasound, MRI, pathology	Dilation and curettage then intrauterine tamponade balloon by Foley, then emergency hysterectomy and 4 cycles of MTX
Al-Bataineh <i>et al.</i> , 2023 (5)	37	Persistent vaginal discharge with streaks of blood and lower abdominal pain 4 M after a miscarriage	43	Diagnostic laparoscopy, pathology	Laparotomy after diagnostic laparoscopy and removal of the mass

HCG: Human chorionic gonadotropin, MTX: Methotrexate, MRI: Magnetic resonance imaging, PTD: Persistent trophoblastic disease, BSO: Bilateral salpingectomy, EMA: Etoposide, Methotrexate, Actinomycin D, EP: Etoposide, Cisplatin, KCL: Potassium chloride

Data availability

Data supporting the findings of this study are available upon reasonable request from the corresponding author.

Author contributions

Concept and design: Sedigheh Hosseinimousa, drafting of the manuscript: Saymaz Navaei, Marzieh Talebian, critical revision of the manuscript for important intellectual content: All authors supervision: Marzieh Talebian.

Conflict of Interest

The authors declare that there is no conflict of interest.

References

[1] Ling Ch, Zhao J, Qi X. Partial molar pregnancy in the cesarean scar: A case report and literature review.

- Medicine 2018; 97: 26-27.
- [2] Zhou L-Y, Zhu X-D, Jiang J, Jiang T-A. Uterine mass after caesarean section: A report of two cases. BMC Pregnancy Childbirth 2020; 20: 508–512.
- [3] Yamada Y, Ohira S, Yamazaki T, Shiozawa T. Ectopic molar pregnancy: Diagnostic efficacy of magnetic resonance imaging and review of the literature. *Case Rep Obstet Gynecol* 2016; 6: 761–767.
- [4] Darling A, Albright BB, Strickland KC, Davidson BA. Molar pregnancy: Epidemiology, diagnosis, management, surveillance. *Curr Obstet Gynecol Rep* 2022; 11: 133–141.
- [5] Al-Bataineh R, Rawashdeh Sh, Lataifeh LN, Alzghoul SM, Al Sharie AH, Obeidat R, et al. Cesarean scar ectopic partial molar pregnancy: A case report and a review of literature. Case Rep Womens Health 2023; 39: e00555.
- [6] Calì G, Timor-Tritsch IE, Palacios-Jaraquemada J, Monteaugudo A, Buca D, Forlani F, et al. Outcome of cesarean scar pregnancy managed expectantly: Systematic review and meta-analysis. *Ultrasound Obstet Gynecol* 2018; 51: 169–175.
- [7] Antoine C, Young BK. Cesarean section one hundred years 1920-2020: The good, the bad and the ugly. *J Perinat Med* 2020; 49: 5–16.
- [8] Biswas R, Saxena P, Gupta U, Choudhary N, Chawla R. Persistent trophoblastic disease at cesarean scar. *Kathmandu Univ Med J* 2016; 56: 376–379.
- [9] El Miski F, Touimi Benjelloun A, Bouab M, Lamrissi A, Fichtali K, Bouhya S. Spontaneous uterine rupture during the first trimester of a partial molar pregnancy in a scar uterus: A rare case report. *Int J Surg Case* Rep 2021; 85: 106229.
- [10] Jin F-Sh, Ding D-Ch, Wu G-J, Hwang K-Sh. Molar pregnancy in a cesarean section scar of uterus. *J Med Sci* 2011; 31: 173–176.
- [11] Wu Ch-F, Hsu Ch-Y, Chen Ch-P. Ectopic molar pregnancy in a cesarean scar. *Taiwanese J Obstet Gynecol* 2006; 45: 343–345.

- [12] Potdar N, Navti OB, McParland P, Khare M, Elson J. Diagnosis and management of ectopic molar caesarean scar pregnancy. *Ultrasound Obstet Gynecol* 2010; 36 (Suppl.): 231.
- [13] Vimercati A, de Gennaro AC, Resta L, Cormio G, Cicinelli E. Sonographic and power doppler evaluation of an invasive mole located in a cesarean scar pregnancy. J Ultrasound Med 2016; 35: 1608– 1612
- [14] Polat I, Yücel B, Davutoglu S, Erdem B, Gedikbasi A. Persistent trophoblastic disease at caesarean scar and its successful treatment with multiple dose systemic methotrexate after suction curettage. J Obstet Gynaecol 2017; 37: 392–394.
- [15] Dagdeviren EG, Dur R, Fadiloglu E, Demirdag E, Ozturk C, Altay M. Molar pregnancy in cesarean section scar: A case report. *Turk J Obstet Gynecol* 2017; 14: 249–251.
- [16] Liu GL, He SC, Shan WJ, Chen HY. Repetitive hydatidiform mole in the cesarean scar: A case report and literature review. Clin Exp Obstet Gynecol 2020; 4: 607–610.
- [17] Jiang H-R, Shi W-W, Liang X, Zhang H, Tan Y. Hydatidiform mole in a scar on the uterus: A case report. *World J Clin Cases* 2020; 26: 1547–1553.
- [18] Cain A, Breen MT, Holtz M, Williams-Brown MY. Robotic-assisted laparoscopic hysterectomy for management of cesarean scar ectopic concerning for a molar pregnancy. J Minim Invasive Gynecol 2022; 29: S37–S86.
- [19] Kriplani I, Srivastava V, Bhardwaj K, Jai N, Kriplani A. Laparoscopic management of partial molar caesarean scar ectopic pregnancy. J Minim Invasive Gynecol 2022; 29: 1221–1223.
- [20] Hfaiedh I, Jaafar W, Mallouli F, Ben Mbarek C, Chiba Y, Khalifa N, et al. A molar pregnancy as a cesarean scar pregnancy: About the ninth case and literature review. Am J Surg Case Rep 2023; 4: 0114–0116.