

Check for updates

Research Article

Effect of hydroalcoholic extract of *Berberis integerrima* and resveratrol on ovarian morphology and biochemical parameters in Letrozole-induced polycystic ovary syndrome rat model: An experimental study

Fatemeh Ashkar¹ M.Sc., Mohammad Hassan Eftekhari¹ Ph.D., Nader Tanideh² D.V.M, M.P.H, Ph.D., Farhad Koohpeyma³ M.Sc., Maral Mokhtari⁴ M.D., Ph.D., Cambyz Irajie⁵ M.D., Ph.D., Aida Iraji⁶ Ph.D.

¹Department of Clinical Nutrition, School of Nutrition and Food Sciences, Shiraz University of Medical Sciences, Shiraz, Iran.

²Stem Cells Technology Research Center, Shiraz University of Medical Sciences, Shiraz, Iran.

³Department of Endocrinology, Endocrinology and Metabolism Research Center, Shiraz University of Medical Sciences, Shiraz, Iran.

⁴Department of Pathology, School of Medicine, Shiraz University of Medical Sciences, Shiraz, Iran.

⁵Department of Medical Biotechnology, School of Advanced Medical Sciences and Technologies, Shiraz University of Medical Sciences, Shiraz, Iran.

⁶Medicinal and Natural Products Chemistry Research Center, Shiraz University of Medical Sciences, Shiraz, Iran.

Corresponding Author:

Nader Tanideh; Stem Cells Technology Research Center, Shiraz University of Medical Sciences, Zand Blvd., Shiraz, Iran.

Postal Code: 7134845794 Tel: (+98) 7132307591 Email: tanidehn@gmail.com

Received 29 May 2019 Revised 14 December 2019 Accepted 1 March 2020

Production and Hosting by Knowledge E

© Ashkar *et al.* This article is distributed under the terms of the Creative Commons Attribution License, which permits unrestricted use and redistribution provided that the original author and source are credited.

Editor-in-Chief: Aflatoonian Abbas M.D.

OPEN ACCESS

Abstract

Background: Resveratrol and *Berberis integerrima* (*B. integerrima*) are known to be natural antioxidants and regulators of human metabolism. However, the effects of resveratrol and *B. integerrima* on the ovarian morphology in polycystic ovary syndrome (PCOS) are not obvious. **Objective:** This study aimed to determine the effect of the hydroalcoholic extract of *B. integerrima* in combination with resveratrol on some biochemical parameters and ovarian morphology in the letrozole-induced PCOS rat.

Materials and Methods: Seventy adult female Sprague-Dawley rats aged 10-12 weeks weighing 200 \pm 20 gr were randomly divided into seven groups (n = 10/each). Group I): normal; Group II): vehicle; Group III): letrozole-induced PCOS 1 mg/kg letrozole orally, rats receiving 1 cc normal saline orally; Group IV): PCOS + receiving 150 mg/kg metformin orally; Group V): PCOS + receiving 20 mg/kg resveratrol orally; Group VI): PCOS + 3 gr/kg barberry orally; and Group VII): PCOS + receiving 3 gr/kg barberry and 20 mg/kg resveratrol orally. All animals were followed-up for 63 days. The biochemical parameters and histological assessments of ovaries were performed.

Results: Resveratrol alone and/or in combination with *B. integerrima* treatment in rats led to a significant decrease in low-density lipoprotein, triglyceride, malondialdehyde, and tumor necrosis factor-alpha concentrations (p = 0.02). The groups IV, V, VI, and VII showed a decrease in insulin resistance and an increase in the superoxide dismutase, total antioxidant capacity, and high-density lipoprotein (p = 0.01). No significant difference was observed between the level of serum glucose in the treatment groups. Number of cystic follicles had a significant decrease in barberry, resveratrol, and their combination groups (p < 0.001).

Conclusion: Resveratrol, *B. integerrima*, and their combination as natural products with fewer side effects might be effective as an alternative medicine in treatment of PCOS.

Key words: Barberry, Resveratrol, Polycystic ovary syndrome, Ovary, Rat.

How to cite this article: Ashkar F, Eftekhari MH, Tanideh N, Koohpeyma F, Mokhtari M, Irajie C, Iraji A. "Effect of hydroalcoholic extract of *Berberis integerrima* and resveratrol on ovarian morphology and biochemical parameters in Letrozole-induced polycystic ovary syndrome rat model: An experimental study," *Int J Reprod BioMed* 2020; 18: 637–650. https://doi.org/10.18502/ijrm.v13i8.7505

1. Introduction

Polycystic ovary syndrome (PCOS) is one of the most common endocrine disorders of fertility in women that affects 6-14% of them during the reproductive years. In the Iranian population, the prevalence of PCOS has been reported to be 7.1%, 11.7%, and 14.6% according to the National Institute of Health, Androgen Excess Society criteria, and the Rotterdam consensus, respectively (1, 2).

This syndrome is associated with a range of reproductive, endocrine, and metabolic specifications, including obesity, being overweight, hyperandrogenism, anovulation, and infertility that results in hyperinsulinism and type II diabetes.

There are numerous researches about inflammation in chronic diseases such as PCOS, and the inflammatory markers include C-reactive (CRP) protein, interleukin (IL) 6, and tumor necrosis factor alpha (TNF- α). As a result of inflammation, the risk of developing type diabetes, cardiovascular disease, ovarian 2 dysfunction, and hyperandrogenism increases because of the free radicals. Furthermore, oxidative damage is aggravated by the decrease in the body's antioxidant defense mechanisms such as superoxide dismutase (SOD) and catalase (CAT) activities that act as free radicals' scavengers. Total antioxidant capacity (TAC) is sensitive to changes in plasma antioxidant levels and degree of insulin resistance. Therefore, a wide range of oxidative stress biomarkers, including malondialdehyde (MDA), protein carbonyl, TAC, SOD, glutathione peroxidase (GPx), and glutathione (GSH) have been tested in the patients (2-4).

Due to the low efficacy and safety of the synthetic drugs and the increased risk of insulin resistance and hyperlipidemia, there is a growing tendency toward the consumption of medicinal plants instead of synthetic compounds (5). *B. integerrima* is a regular ingredient of Iranian cuisine (6). The high antioxidant capacity of this plant is because of the presence of natural flavonoids and phenolic compounds such as anthocyanins and carotenoids in *Berberis* which are known to be antidiabetic, anticancer, and antimicrobial natural agents. Research on the cytotoxicity of *B. integerrima* extract demonstrated no cellular toxicity (7-9).

Resveratrol (3, 5, 4'-trihydroxy-trans-stilbene) is commonly found in grapes, peanuts, and some types of berries as a natural polyphenolic compound. It is recognized as a powerful antioxidant with antiplatelet, anticancer, antiinflammation, and antiaging effects. Several studies have demonstrated direct antioxidant effects of resveratrol, and its protective effects may be due to the enhancement of antioxidant capacity in both humans and rodents (10, 11). As a result, antioxidants are extremely important because they inactivate the reactive species and increase the protection of biological sites (9).

In this study, the effectiveness of resveratrol, *B. integerrima*, and their combination were evaluated in the PCOS rat models for the first time. Moreover, the biochemical parameters, including oxidative stress, inflammatory and lipid profiles, as well as ovarian pathology were determined.

2. Materials and Methods

2.1. Induction of PCOS

Seventy adult female Sprague-Dawley rats aged 10-12 wk weighing 200 ± 20 gr were used in this experimental study. The rats were kept ad libitum in steel cages with controlled temperature and humidity, 22 ± 2 -C and $55 \pm 5\%$, respectively, at 12 hr light/dark cycle. Letrozole orally induced PCOS in rats; this model has histological and biochemical similarities with PCOS in humans. This was done by inducing 1 mg/kg letrozole (Aburaihan Pharma.co., Tehran, Iran)dissolved in 0.9% NaCl solution (Razi Pharma.co., Tehran, Iran) administered orally for 21 days (12). The flowchart of the study is shown in Figure 1.

2.2. Experimental design

The rats were randomly divided into seven groups (n = 10/ each) as follows:

• Group (I): control, healthy rats not receiving any interventions;

• Group (II): vehicle, healthy rats receiving 1 cc normal saline for 63 days;

• Group (III): letrozole-induced PCOS (Aburaihan Pharma.co., Tehran, Iran), rats receiving 1 cc normal saline for 42 days orally;

• Group (IV): PCOS + receiving 150 mg/kg metformin (Shafa Pharma.co., Tehran, Iran) dissolved in 1 cc normal saline for 42 days orally, after letrozole-induced PCOS (13);

• Group (V): PCOS + receiving 20 mg/kg resveratrol (Nutrivit Co., USA) dissolved in 1 cc normal saline for 42 days orally, after letrozoleinduced PCOS (11);

• Group (VI): PCOS + 3 gr/kg barberry dissolved in 1 cc normal saline for 42 days orally, after letrozole-induced PCOS (14);

• Group (VII): PCOS + receiving 3 gr/kg barberry and 20 mg/kg resveratrol dissolved in 1 cc normal saline for 42 days orally, after letrozole-induced PCOS.

All animals were weighed on day 1, after PCOS induction (day 21), and at the end of the study (day 63). After 63 days, all study groups were made to fast overnight and were anesthetized via ketamine (Alfasan.co., Holland) (100 mg/kg) and xylazine (Alfasan.co., Holland) (10 mg/kg). Blood samples were collected by cardiocentesis, and their sera were separated to be used for the assessment of biochemical parameters. Afterward, the animals were sacrificed and their ovaries were harvested, cleaned of fat, weighed, and fixed in 10% formalin.

2.3. Barberry extract preparation

To prepare the extract, powdered fruit of *B. integerrima* (herbarium number 2518) was mixed with 70% ethanol (Razi Pharma.co., Tehran, Iran), stirred for 72 hr, and placed in a percolator. The remainders were placed in rotary devices and dried in a vacuum in color glass until usage.

2.4. Antioxidant activity

2, 2-diphenyl-1-picrylhy-drazyl (DPPH) assay is a powerful technique to determine the scavenging potential of antioxidant. DPPH is characterized as a stable radical containing the delocalization electron with deep violet color (15). The odd electron of DPPH absorbed a hydrogen atom from antioxidants and the reduction of violet color took place. The antioxidant capacity was calculated by measuring the reduction in the absorbance at 517 nm. The modified Brand-Williams method has been used in this study (16). Plants extract was diluted with methanol at various concentrations. Quercetin as a positive control was used. A stock solution of DPPH (110 µM) was prepared freshly by dissolving the appropriate amount in methanol. A volume of 20 µl of different concentrations of the sample extract or standard liquid and 180 µl of methanol (with or without DPPH) were mixed in 96-well plate at 25°C temperature for 30 min (17).

The DPPH scavenging effect was calculated as follows:

Scavenging effect (%) =

$$\frac{A0 - A1}{A0} \times 100$$

Where A_0 is the absorbance of the control, and A_1 is the absorbance in the presence of

the sample. All determinations were performed in triplicate.

2.5. Determination of total phenolic content (TPC) by Folin-Ciocalteu assay

Based on the Folin-Ciocalteu method, 10 μ L of Folin-Ciocalteu reagent and 5 μ L of the tested sample or gallic acid as standard were added to 96-well plate and diluted with 160 μ L distilled water. The contents were then mixed thoroughly for around 10 min. After 10 min of incubation, 30 μ L of 25% Na₂CO₃ was added and the mixture was further incubated for 90 min at room temperature in the dark. Finally, the absorbance was measured at 725 nm (18) and the concentration of the total phenolic was calculated as milligrams of gallic acid equivalents per gram of dry extract.

2.6. Biochemical markers

Fasting blood glucose (FBG) was measured by an enzymatic colorimetric method using a

biochemical Auto-analyzer (BT-1500, Italy) and a commercial diagnostic kit (Pars Azmoon Co., Iran).

Lipid profiles [total cholesterol (TC), triglyceride (TG), low-density lipoprotein (LDL), and highestimated lipoprotein (HDL)] were density via the enzymatic colorimetric method Auto-analyzer (BTusing а biochemical 1500, Italy) and the kits (Pars Azmoon Co., Iran).

SOD and TAC were determined via the enzymatic colorimetric method with the microplate reader using enzymatic kits (ZV-TAC-A96) purchased from Zellbio Co., Germany. Additionally, MDA activity was determined via spectrophotometric analysis using thiobarbituric acid reactive substances (TBARS) method (19).

Plasma insulin level was measured via enzymelinked immunosorbent assay (ELISA) method using insulin kits (Rat Insulin Mercodia 10-1250-01, Sweden) (2).

The homeostasis model assessment of insulin resistance (HOMA-IR) was calculated using the following formula (20):

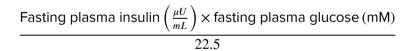

TNF- α was measured by the ELISA method using TNF- α kits (865.000.96 Diaclone, France) (21).

2.7. Ovarian histopathology

Consecutive serial sections with 5-micron thickness from formalin-fix ovary were prepared,

and then from each 10 sections one slide and from each ovarian sample 3 sections stained with hematoxylin were and eosin (22). The thin sections were dehydrated, cleared, and eventually mounted within Entellan® (Merck Co., Germany) and cover slipped. The prepared slides were evaluated using a light microscope (Olympus CX31, Japan).

Ashkar et al.

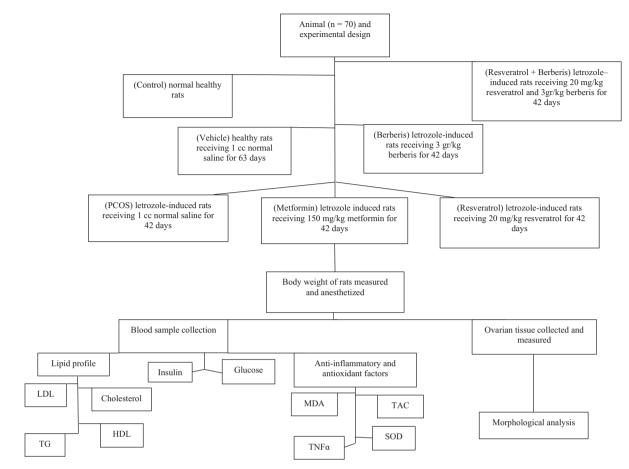

Figure 1. Flow chart of the experimental design. PCOS Polycystic ovary syndrome; MDA, Malondialdehyde; TAC: Total antioxidant capacity; SOD: Superoxide dismutase; TNF-α: Tumor necrosis factor alpha; LDL: Low-density lipoprotein; HDL: High-density lipoprotein; TG: Triglyceride.

2.8. Ethical consideration

The study was conducted in accordance with the recommendations of the European Council Directive (86/609/EEC) on November 24, 1986, regarding the protection of animals used for experimental purposes (http://data.europa.eu/eli/ dir/1986/609/oj). The animal protocols were also approved by the Ethics Committee of Shiraz University of Medical Sciences, Shiraz, Iran (Code: IR. SUMS. REC.1394.S1208).

2.9. Statistical analysis

The results have been reported as mean \pm standard deviation. Additionally, data were

analyzed using one-way analysis of variance (ANOVA) followed by Tukey's test. P < 0.05 was considered to be statistically significant. All analyses were done using the SPSS statistical software, version 22 (SPSS Inc., Chicago, IL, USA).

3. Results

3.1. Biochemical assessment

According to Table I, the PCOS-induced group caused significant changes in serum lipid levels compared to the controls. Additionally, TG, TC, and LDL levels meaningfully increased (p = 0.02, p = 0.01, and p = 0.01, respectively), while the HDL level decreased significantly (p = 0.01) compared to the controls. However, metformin, barberry, and resveratrol significantly reduced TG (p = 0.01), TC (p = 0.01), and LDL (p = 0.01) levels compared to the group with PCOS. Nevertheless, the results showed no significant changes between the barberry + resveratrol rats and resveratrol, and barberry groups related to the levels of HDL, LDL, TC, and TG (p \leq 0.05). There was no significant difference between the treatment groups.

The effects of barberry and resveratrol on antioxidant activity and inflammatory factors are presented in Figure 2. Accordingly, the PCOS-induced group (without treatment) showed a significant decrease in SOD (p = 0.01) and TAC (p = 0.04) levels, but an increase in TNF α (p = 0.01) and MDA (p = 0.01) concentrations. Treatment with metformin, resveratrol, and barberry could restore SOD (p = 0.01) and TAC (p = 0.01) levels close to those in the control groups. However, MDA (p = 0.01) and TNF- α (p = 0.02) levels reduced significantly in metformin-, resveratrol-, and barberry-treated groups in comparison to the control groups. Nonetheless, between significant differences no the barberry + resveratrol rats and those in the resveratrol and barberry groups related to MDA, SOD, TNF- α , and TAC concentrations (p = 0.99) were observed. There was no significant difference between the treatment groups.

Table II shows the ovarian weights of rats in the control and experimental groups. The ovarian

weight increased significantly in the PCOS rats in comparison to the control rats (p = 0.01). Treatment with metformin, barberry, resveratrol, and barberry + resveratrol significantly decreased the ovarian weight in PCOS rats after 42 days (p = 0.01). The ovarian weights were not significant between the barberry + resveratrol rats and those in the resveratrol and barberry groups (p = 0.99).

3.2. Insulin resistance

According to the results presented in Table II, the insulin level and HOMA-IR score significant changes in the metformin-, resveratrol-, and barberry-treated groups compared to the control groups (p = 0.007, p = 0.004, respectively) demonstrated significant differences. The results also demonstrated no significant differences between the barberry + resveratrol rats and those in resveratrol and barberry groups with respect to insulin level, glucose level, and HOMA-IR score (p = 0.99).

3.3. Histomorphological changes

In this study, a significant decrease in the number of preantral follicles, antral follicles, graafian follicles, and corpus luteum in PCOS group compared to the control and vehicle (p = 0.01) groups is observed (Figure 3A-D). On the other hand, the number of follicles increased significantly in comparison with PCOS (p = 0.01). The number of atretic and cystic follicles increased significantly

in the PCOS group in contrast with the control and vehicle groups; while, on the other hand, they decreased significantly in barberry, resveratrol and their combination groups (p = 0.01) (Figure 3E-F). Ovarian sections of control group animals exhibited healthy follicles with oocytes at different development stages (Figure 4A). PCOSinduced group exhibited numerous subcapsular cysts with very thin or no granulosa layers. Additionally, complete absence of corpora lutea were noticed, representing anovulation. Few follicles were observed at their early stages of development. In addition, they were accompanied by atretic follicles containing fluid-filled antrum and a larger number of pyknotic granulosa cells (Figure 4B). On the other hand, metformin treatment group led to the removal of the cysts and appearance of healthy follicles and corpora lutea (Figure 4C). Sections of the resveratrol (20 mg/kg) group exhibited larger follicles and few corpora lutea. Indeed, the cysts were absent and normal-sized healthy follicles were found different development (Figure at stages Photomicrograph 4D). from the barberry

group revealed an increase in this group's corpus luteum (Figure 4E). Treatment with barberry and resveratrol also resulted in the appearance of many corpora lutea and antral follicles with clearly differentiated oocytes, granulosa cell layers, corona radiates, cumulus oophorus, and theca cells (Figure 4F).

3.4. Determination of TPC and antioxidant activity

The DPPH antioxidant assay was performed to determine the ability of the sample to inactivate DPPH radical. The IC₅₀ of Berberis hydroalcholic extract and Quercetin as positive control were 33.1 \pm 1.07 µg/mL and 9.43 \pm 2.26 µM, respectively.

The TPC of the extract as determined by Folin-Ciocalteu method are reported as gallic acid equivalent. As expected, the amount of total phenolic compounds was found to be rich in Berberis hydroalcoholic extract (214.12 \pm 6.95 mg GAE/gr dry extract). Values were expressed as mean \pm standard error of mean (SEM) of triplicate experiments.

Groups	LDL (mg/dl)	HDL (mg/dl)	TG (mg/dl)	Cholesterol (mg/dl)
Control	83.35 ± 3.43	45.40 ± 2.96	78.86 ± 4.66	115.2 ± 2.67
Vehicle	85.26 ± 4.10	44.20 ± 1.93	81.22 ± 7.09	114.3 ± 2.77
PCOS	114.7 ± 4.15†	31.50 ± 2.00†	111.43 ± 8.04†	131.6 ± 3.11†
PCOS + Met	91.80 ± 2.74*	38.10 ± 2.66	75.56 ± 7.31*	111.2 ± 4.44*
PCOS + Rez	93.25 ± 2.87*	41.90 ± 2.30	81.50 ± 3.67*	118.6 ± 2.49
PCOS + berberis	93.57 ± 1.85*	36.40 ± 2.39	78.78 ± 6.42*	113.8 ± 2.60*
PCOS + Rez + berberis	92.64 ± 1.75*	44.40 ± 3.06*	73.89 ± 5.71*	114.6 ± 3.98*

Table I. Measurements of lipid profiles in different groups

PCOS: Polycystic ovary syndrome; Met: Metformin; Rez: Resveratrol; LDL: Low-density lipoprotein; HDL: High density lipoprotein; TG: Triglyceride, Data presented as Mean ± SD

 $\pm p < 0.05$, PCOS vs. control and vehicle groups; $\pm P < 0.05$, PCOS group vs. PCOS + Met, PCOS + Rez

Groups	Ovarian weight (mg)	Insulin (µu/ml)	Glucose (mmol/L)	HOMA-IR
Control	0.021 ± 0.001	9.85 ± 1.71	5.89 ± 0.49	2.58 ± 0.38
Vehicle	0.020 ± 0.001	8.78 ± 2.16	6.36 ± 0.36	2.48 ± 0.63
PCOS	0.045 ± 0.002†	20.47 ± 4.58†	6.49 ± 0.41	5.90 ± 1.49†
PCOS + Met	$0.024 \pm 0.002^{*}$	10.41 ± 1.43*	6.13 ± 0.68	2.84 ± 0.72*
PCOS + Rez	0.028 ± 0.001*	10.57 ± 1.76*	6.69 ± 0.34	3.15 ± 1.08*
PCOS + berberis	$0.029 \pm 0.002^*$	8.68 ± 1.53*	6.10 ± 0.32	$2.36 \pm 0.23^{*}$
PCOS + Rez + berberis	0.026 ± 0.001*	9.47 ± 1.78*	5.94 ± 0.26	$2.50 \pm 0.88^{*}$

Table II. Measurements of insulin and glucose concentrations, HOMA-IR score, and ovarian weight in different groups

Data presented as Mean \pm SD

PCOS: Polycystic ovary syndrome; Met: Metformin; Rez: Resveratrol Homa-IR: Homeostatic model assessment for insulin resistance

†p < 0.05, PCOS vs. control and vehicle groups; *p < 0.05 PCOS group vs. PCOS + Met, PCOS + Rez, PCOS + berberis, and PCOS + Rez + berberis groups

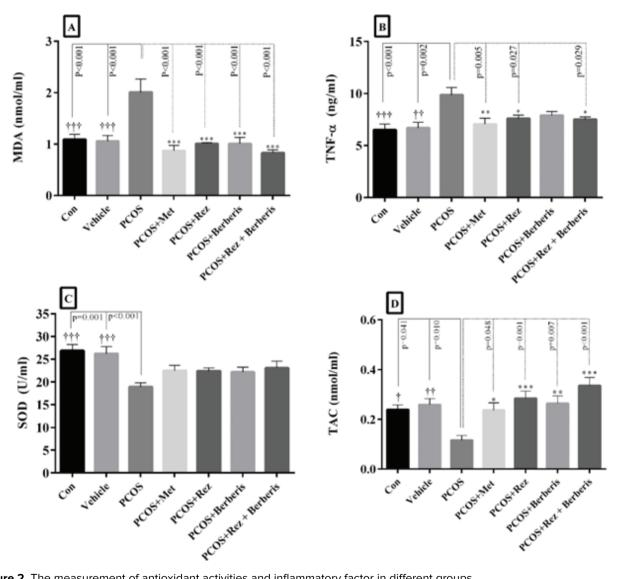

Figure 2. The measurement of antioxidant activities and inflammatory factor in different groups.

PCOS: Polycystic ovary syndrome; Met: Metformin; Rez: Resveratrol; MDA: Malondialdehyde; TNF-α: Tumor necrosis factor-α; SOD: Superoxide dismutase; TAC: Total antioxidant capacity

†p < 0.05, PCOS vs control and vehicle groups; *p < 0.05, PCOS vs PCOS + Met, PCOS + Rez, PCOS + berberis, and PCOS + Rez + berberis groups

*p < 0.05, †p < 0.05, **p < 0.01, ††p < 0.01, ***p < 0.001, ††p < 0.001, †††p < 0.001

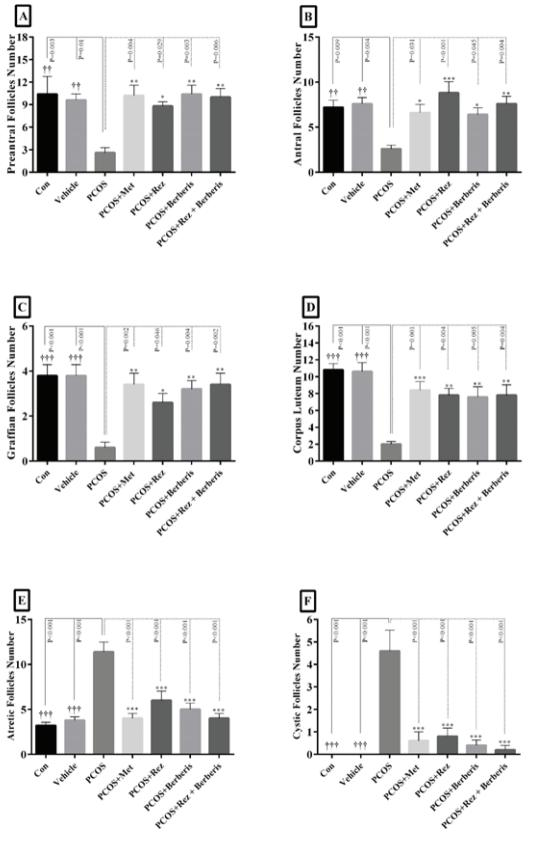

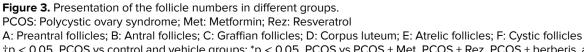

†p < 0.05, PCOS vs control and vehicle groups; *p < 0.05, PCOS vs PCOS + Met, PCOS + Rez, PCOS + berberis, and PCOS + Rez + berberis groups, *p < 0.05, $\dagger p$ < 0.05, **p < 0.01, $\dagger \dagger p$ < 0.01, ***p < 0.01, $\dagger \dagger p$ < 0.001, $\dagger \dagger \dagger p$ < 0.001

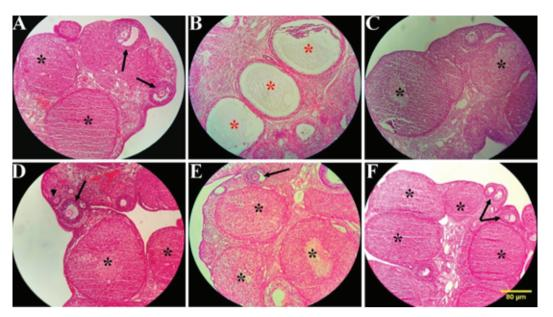

Figure 4. Images of ovaries in different stages of the intervention. (Magnification ×100). (A) Control group. (B) PCOs group. (C) PCOS + metformin group. (D) PCOS + resveratrol group. (E) PCOS + barberry group. (F) PCOS + resveratrol + barberry group. The arrows in A, D, E, and F indicate normal antral follicles. The red stars in B indicate ovarian cysts. The black stars in A, C, D, E, and F indicate corpus luteum, and pick arrow in D indicate preantral follicles.

4. Discussion

Generally, the animal models are used to gain clinical insight and high degree of evolutionary conservation into human reproductive disorders, especially PCOS (23). PCOS induced by letrozole is histologically and biochemically similar to PCOS in humans that increases testosterone but decreases progesterone and estrogen levels, eventually leading to the appearance of cysts that inhibit the aromatase enzyme (24). Based on Webber and colleagues study in 2003, PCOS could result in an increase in the number of antral follicles, ovarian stroma, hyperplasia theca cells, and ovarian cortical thickness (25). Moreover, it can be concluded that the number of primordial and primary forms of prenatal follicles is increased in PCOS compared with normal ovaries. Indeed, the number of primary follicles (early growing) is increased significantly in both ovulatory and anovulatory PCOS, with a reciprocal decrease in the proportion of primordial follicles compared to normal ovaries. These results are in line with those of the present investigation.

The histomorphological slides in the resveratrol group showed fewer cysts and the presence of corpus luteum in the ovaries, indicating follicle maturation and ovulation. This was in the same line with the results of a previous study by Ergenoglu and co-workers In that study, the treatment of PCOS-induced rats with 10 mg/kg resveratrol led to the development of antral follicles to the normal state (11). These favorable changes indicate that barberry, resveratrol, and their combination may have positive effects on PCOS symptoms. Interestingly, the histomorphological changes in the barberry, resveratrol, and their combination groups were totally comparable to those in the metformintreated group.

In this study, it was found that *B. integerrima* is a predominant source of antioxidant (DPPH, assay, $IC_{50} = 33.1 + 1.07 \mu g/mL$). Our data are supported by a few investigations on antioxidant activity and phenolic content amounts of Berberis species (26-28). High amounts of antioxidant and polyphenol present in Berberis act as free radical scavengers, making it a necessary aid to human health. Our results revealed a significant increase in body weight among the rats suffering from letrozole-induced PCOS in comparison with the control and vehicle groups, which was consistent with the results obtained by Maharjan (29). On the other hand, our findings confirmed that there is a significant decrease in body weight in the groups treated with barberry, metformin, and resveratrol. These effects are consistent with the previously published data.

Evidence indicate that there is an excessive occurrence of alterations in lipid profiles and lipedema in women with PCOS (30). The current results demonstrated that barberry extract and resveratrol could reduce TC, LDL, and TG levels following an increase in HDL concentrations. Besides, the simultaneous use of barberry and resveratrol provides better results in comparison with metformin in terms of HDL and TG concentration.

Recent studies have shown that Peroxisome proliferation-activated receptor- α (PPAR- α) is predominantly expressed in tissues that have fatty acids metabolizing function such as liver, heart, kidney, and muscles. Activation of PPAR- α could reduce serum TG and also raise HDL level. Barberry is able to activate PPAR- α and AMP-activated protein kinase (AMPK) which is accompanied by reduction of lipid accumulation in adipocytes (31). Similarly, Derosa and colleagues examined the potential application of Berberine in the regulation of plasma lipids in patients with cardiovascular diseases and found that Berberine present in barberry could decrease TC, LDL, and TG levels following an increase in HDL concentration (32).

Another study found that Berberine might improve the liver function and secretion of bile acids. It seems that the high levels of polyphenolic compounds might inhibit intestinal cholesterol absorption, inactivate 3-hydroxy-3-methyl-glutaryl-CoA reductase (HMGCoA) enzyme, and reduce the intestinal production of chylomicrons in berberine which in turn results in constructive effects of this substance on lipid profiles (33).

The hypocholesterolemia-inducing effect of resveratrol may be explained by its phenolic hydroxyls compounds that result in oxidation of unsaturated fatty acids, as well as a decrease in circulating cholesterol, downregulation of HMG-CoA reductase, and an increase in the expression of the LDL receptors (LDL-R) in hepatocytes. In addition, it is reported that the alternations in medium and long-chain triglyceride concentrations, decreased apolipoprotein C-III, reduced activity of hepatic acyl-CoA cholesterol acyltransferase, and the upregulation of genes involved in lipid metabolism might be linked to the hypotriglyceridemic effect of resveratrol which is in line with our findings (34-36).

A clinical trial demonstrated that 250-1000 mg daily consumption of resveratrol declined LDL in patients with type II diabetes. In the same way, treatment with resveratrol (150 mg daily) lowered plasma TG in healthy obese men (37).

It was previously reported by Victor and colleagues that changes in the mitochondrial membrane potentially resulted in the activation of kappa B nuclear factor (a pro-inflammatory transcription factor) that induces reactive oxygen species (ROS), TNF- α , and endothelial dysfunction in patients with PCOS (38). Although, TNF- α could increase the inflammatory factors such as IL-1, IL-6, and inducible nitric oxide synthase, resveratrol might play an essential role in inhibiting the expression of inflammatory factors (39). A number of studies showed that resveratrol could decrease TNF- α concentration and improve SOD and glutathione peroxidase 1 levels, in addition to disabling superoxide and

hydrogen peroxide which is in correlation with the findings of the present study (40, 41). A number of studies suggested that Berberine exerts its antiinflammatory effects by inhibiting cyclooxygenase-2, which is an enzyme that is responsible for inflammation, as well as nuclear factor kappalight-chain-enhancer of activated B cells. In this way, it directly scavenges superoxide-free radicals in the system, increases the expression of sirtuin 1, and decreases oxidative stress by reducing expression of nicotinamide and adenine dinucleotide phosphate oxidase which are critical sources for ROS production in cells. In line with the present research, the review study performed by Imenshahidi and co-workers showed that barberry and resveratrol might suppress TNF-a, IL-1, nitric oxide (NO), and MDA through the aforementioned mechanism (9, 19, 42, 43). According to this mechanism, resveratrol and barberry increase SOD and TAC levels. As a result, the simultaneous consumption of barberry and resveratrol increased the antioxidant activity and significantly reduced the inflammation in the PCOS group compared with the metformin group at TAC level. In other words, the simultaneous consumption of barberry and resveratrol led to more desirable results possibly due to their synergistic effects.

The high prevalence of abnormal blood sugar levels in PCOS patients indicates the presence of deficiencies in insulin secretion as well as its function. One study found that androgens could cause insulin resistance and change insulin action in the target tissues in PCOS patients, which may eventually increase visceral adiposity and reduce the secretion of adiponectin, which is the major insulin-sensitizing adipokine (44).

According to the studies, resveratrol and barberry might reduce insulin resistance by regulating insulin signaling pathway through increasing protein kinase B (PKB) expression. This is following the increase in the activity of peroxisome proliferator-activated receptor-gamma (PPAR- γ) and expression of glucose transporter type 4, sirtuin 1, and enhancing glucose uptake in the absence of insulin. In addition, the inhibition of insulin secretion from new island cells, reducing intestinal glucose absorption by inhibiting α -glucosidase activity, and stimulating healthy pancreatic beta cells are other results of this pathway. A study has discovered that berberine reduces insulin resistance in metabolic syndrome (45-47).

The results of this study revealed that the administration of barberry extract and resveratrol in adult female rats with PCOs can lead to significant changes in their insulin resistance.

However, there were no significant changes in the serum glucose levels. This might be a result of low antioxidant dosages and short study duration.

5. Conclusion

In conclusion, it can be stated that the combination of Resveratrol and *B. integerrima* (as natural products) can decrease biochemical factors related to the pathogenesis of PCOS. They have the promising antioxidant capacity and anti-inflammatory activities that might ameliorate the complications, and they might be able to regenerate the ovarian morphology to the normal state. Future studies in larger groups, as well as randomized clinical trials on resveratrol and barberry, will help researchers in introducing new treatments for PCOS patients.

Acknowledgments

The present article has been extracted from project no. IR.sums.REC. 1394.S1208 approved by the Shiraz University of Medical Sciences, Shiraz, Iran. The authors hereby thank the Center of Comparative and Experimental Medicine and the Pathology Laboratory of Shahid Faghihi Hospital for their cooperation in the research. They also wish to thank Ms. A. Keivanshekouh at the Research Improvement Center of Shiraz University of Medical Sciences for improving the language of the manuscript. This research did not receive any specific grant from funding agencies in the public, commercial, or not-for-profit sectors.

Conflicts of Interest

None declared.

References

- Zahiri Z, Sharami SH, Milani F, Mohammadi F, Kazemnejad E, Ebrahimi H, et al. Metabolic syndrome in patients with polycystic ovary syndrome in Iran. *Int J Fertil Steril* 2016; 9: 490–496.
- [2] Ghowsi M, Khazali H, Sisakhtnezhad S. The effect of resveratrol on oxidative stress in the liver and serum of a rat model of polycystic ovary syndrome: An experimental study. Int J Reprod Biomed 2018; 16: 149–158.
- [3] Bailey B, Phinney S, Volek J. Polycystic Ovarian Syndrome, Insulin Resistance and Inflammation. Retrieved (2019, February 2) from https://blogvirtahealthcom/ pcos-polycystic-ovarian-syndrome. 2019.
- [4] Ziaee A, Oveisi S, Abedini A, Hashemipour S, Karimzadeh T, Ghorbani A. Effect of metformin and pioglitazone treatment on cardiovascular risk profile in polycystic ovary syndrome. Acta Med Indones 2012; 44: 16–22.
- [5] Kwon CY, Lee B, Park KS. Oriental herbal medicine and moxibustion for polycystic ovary syndrome: A metaanalysis. *Medicine* 2018; 97: e12942–e12954.
- [6] Minaiyan M, Ghannadi A, Mahzouni P, Jaffari-Shirazi E. Comparative study of Berberis vulgaris fruit extract and berberine chloride effects on acetic acid-induced colitis in rats. *Iran J Pharm Res* 2011; 10: 97–104.
- [7] El-Wahab AEA, Ghareeb DA, Sarhan EEM, Abu-Serie MM, El Demellawy MA. In vitro biological assessment of berberis vulgaris and its active constituent, berberine: antioxidants, anti-acetylcholinesterase, anti-diabetic and anticancer effects. *BMC Complement Altern Med* 2013; 13: 218–229.
- [8] Lazavi F, Mirmiran P, Sohrab G, Nikpayam O, Angoorani P, Hedayati M. The barberry juice effects on metabolic factors and oxidative stress in patients with type 2 diabetes: a randomized clinical trial. *Complement Ther Clin Pract* 2018; 31: 170–174.
- [9] Kumar A, Chopra K, Mukherjee M, Pottabathini R, Dhull DK. Current knowledge and pharmacological profile of berberine: An update. *Eur J Pharmacol* 2015; 761: 288– 297.

- [10] Tomé-Carneiro J, Larrosa M, González-Sarrías A, Tomas-Barberan FA, Teresa Garcia-Conesa M, Carlos Espin J. Resveratrol and clinical trials: the crossroad from in vitro studies to human evidence. *Curr Pharm Des* 2013; 19: 6064–6093.
- [11] Ergenoglu M, Yildirim N, Sahingoz Yildirim AG, Yeniel O, Erbas O, Yavasoglu A, et al. Effects of resveratrol on ovarian morphology, plasma anti-mullerian hormone, IGF-1 levels, and oxidative stress parameters in a rat model of polycystic ovary syndrome. *Reprod Sci* 2015: 22: 942–947.
- [12] Baravalle C, Salvetti NR, Mira GA, Pezzone N, Ortega HH. Microscopic characterization of follicular structures in letrozole-induced polycystic ovarian syndrome in the rat. *Arch Med Res* 2006; 37: 830–839.
- [13] Di Pietro M, Parborell F, Irusta G, Pascuali N, Bas D, Bianchi MS, et al. Metformin regulates ovarian angiogenesis and follicular development in a female polycystic ovary syndrome rat model. *Endocrinology* 2015; 156: 1453–1463.
- [14] Tanideh N, Afaridi E, Mehrabani D, Azarpira N, Hosseinzadeh M, Amini M, et al. The healing effect of berberis vulgaris in acetic acid-induced ulcerative colitis in rat. *Middle-East J Sci Res* 2014; 21: 1288–1294.
- [15] Iraji A, Firuzi O, Khoshneviszadeh M, Nadri H, Edraki N, Miri R. Synthesis and structure-activity relationship study of multi-target triazine derivatives as innovative candidates for treatment of Alzheimer's disease. *Bioorg Chem* 2018; 77: 223–235.
- [16] Brand-Williams W, Cuvelier ME, Berset C. Use of a free radical method to evaluate antioxidant activity. *LWT-Food science and Technology* 1995; 28: 25–30.
- [17] Koohi-Hosseinabadi O, Ranjbar Z, Sepehrimanesh M, AndisheTadbir A, Poorbaghi SL, Bahranifard H, et al. Biochemical, hematological, and pathological related healing effects of Elaeagnus angustifolia hydroalcoholic extract in 5-fluorouracil-induced oral mucositis in male golden hamster. *Enviro Sci Pollut Res Int* 2017; 24: 24447– 24453.
- [18] Tanideh N, Bahrani M, Khoshnood-Mansoorkhani MJ, Mehrabani D, Firoozi D, Koohi-Hosseinabadi O, et al. Evaluating the effect of melillotus officinalis L. Aqueous extracts on healing of acetic acid-induced ulcerative colitis in male rats. *Ann Colorectal Res* 2016; 4: e42856–e42862.
- [19] Valavi M, Mezginejad F, Haghighi F, Hemmati M, Zarban A, Rabiei Gask E. Effectiveness of aqueous and alcoholic extracts of barberry, jujube, and saffron against oxidative stress in streptozotocin-induced diabetic rats. *Mod Care J* 2016; 13: e11162–e11167.
- [20] Fonseca ÉJNdC, Rocha TPO, Nogueira IAL, Melo JBd, Silva BLE, Lopes EJ, et al. Metabolic syndrome and insulin resistance by HOMA-IR in menopause. *Int J Cardiovasc Sci* 2018; 31: 201–208.
- [21] Ihsan I, Tehreem A, Rasool S. Significance of TNF-Alpha and insulin resistance in women with polycystic ovarian syndrome. *Pakistan J Med Health Sci* 2018; 12: 459–463.
- [22] Manneras L, Cajander S, Holmang A, Seleskovic Z, Lystig T, Lönn M, et al. A new rat model exhibiting both ovarian and metabolic characteristics of polycystic ovary syndrome. *Endocrinology* 2007; 148: 3781–3791.
- [23] Walters KA, Bertoldo MJ, Handelsman DJ. Evidence from animal models on the pathogenesis of PCOS. *Best Pract Res Clin Endocrinol Metab* 2018; 32: 271–281.

- [24] Noorafshan A, Ahmadi M, Mesbah SF, Karbalay-Doust S. Stereological study of the effects of letrozole and estradiol valerate treatment on the ovary of rats. *Clin Exp Reprod Med* 2013; 40: 115–121.
- [25] Webber LJ, Stubbs S, Stark J, Trew GH, Margara R, Hardy K, et al. Formation and early development of follicles in the polycystic ovary. *Lancet* 2003; 362: 1017–1021.
- [26] Charehsaz M, Sipahi H, Celep E, Üstündağ A, Ülker ÖC, Duydu Y, et al. The fruit extract of Berberis crataegina DC: exerts potent antioxidant activity and protects DNA integrity. DARU J Pharm Sci 2015; 23: 24–30.
- [27] Sabahi Z, Farmani F, Soltani F, Moein M. DNA protection, antioxidant and xanthine oxidase inhibition activities of polyphenol-enriched fraction of Berberis integerrima Bunge fruits. *Iran J Basic Med Sci* 2018; 21: 411–416.
- [28] Sharifi F, Poorakbar L. The survey of antioxidant properties of phenolic compounds in fresh and dry hybrid Barberry fruits (Berberis integerrimax vulgaris). *Cumhuriyet Üniversitesi Fen-Edebiyat Fakültesi Fen Bilimleri Dergisi* 2015; 36: 1609–1617.
- [29] Maharjan R, Nagar PS, Nampoothiri L. Effect of Aloe barbadensis Mill. formulation on Letrozole induced polycystic ovarian syndrome rat model. *J Ayurveda Integr Med* 2010; 1: 273–279.
- [30] Padalkar RK, Patil SM, Andure DV, Bhagat SS, Raut AM. Study of hormone and lipid profile in polycystic ovarian syndrome women between the age 18 to 30 years. *J Pract Biochem Biophys* 2017; 2: 11–15.
- [31] Hadi A, Arab A, Ghaedi E, Rafie N, Miraghajani M, Kafeshani M. Barberry (Berberis vulgaris L.) is a safe approach for management of lipid parameters: A systematic review and meta–analysis of randomized controlled trials. *Complement Ther Med* 2019; 43: 117–124.
- [32] Derosa G, D'Angelo A, Bonaventura A, Bianchi L, Romano D, Maffioli P. Effects of berberine on lipid profile in subjects with low cardiovascular risk. *Expert Opin Biol Ther* 2013; 13: 475–482.
- [33] Shamsa F, Ahmadiani A, Khosrokhavar R. Antihistaminic and anticholinergic activity of barberry fruit (Berberis vulgaris) in the guinea-pig ileum. *J Ethnopharmacol* 1999; 64: 161–166.
- [34] Simental-Mendía LE, Guerrero-Romero F. Effect of resveratrol supplementation on lipid profile in subjects with dyslipidemia: A randomized double-blind, placebocontrolled trial. *Nutrition* 2019; 58: 7–10.
- [35] Cho IJ, Ahn JY, Kim S, Choi MS, Ha TY. Resveratrol attenuates the expression of HMG-CoA reductase mRNA

in hamsters. *Biochem Biophys Res Commun* 2008; 367: 190–194.

- [36] Yashiro T, Nanmoku M, Shimizu M, Inoue J, Sato R. Resveratrol increases the expression and activity of the low density lipoprotein receptor in hepatocytes by the proteolytic activation of the sterol regulatory elementbinding proteins. *Atherosclerosis* 2012; 220: 369–374.
- [37] Bonnefont-Rousselot D. Resveratrol and cardiovascular diseases. *Nutrients* 2016; 8: 250–273.
- [38] Victor VM, Rocha M, Bañuls C, Alvarez A, de Pablo C, Sanchez-Serrano M, et al. Induction of oxidative stress and human leukocyte/endothelial cell interactions in polycystic ovary syndrome patients with insulin resistance. J Clin Endocrinol Metab 2011; 96: 3115–3122.
- [39] Zhu X, Liu Q, Wang M, Liang M, Yang X, Xu X, et al. Activation of Sirt1 by resveratrol inhibits TNF-alpha induced inflammation in fibroblasts. *PloS One* 2011; 6: e27081.
- [40] Zhu J, Yong W, Wu X, Yu Y, Lv J, Liu C, et al. Antiinflammatory effect of resveratrol on TNF-α-induced MCP-1 expression in adipocytes. *Biochem Biophys Res Commun* 2008; 369: 471–477.
- [41] Sebastiano M, Eens M, Messina S, AbdElgawad H, Pineau K, Beemster GTS, et al. Resveratrol supplementation reduces oxidative stress and modulates the immune response in free–living animals during a viral infection. *Functional Ecology* 2018; 32: 2509–2519.
- [42] Imenshahidi M, Hosseinzadeh H. Berberis vulgaris and berberine: An update review. *Phytother Res* 2016; 30: 1745–1764.
- [43] Li Z, Geng YN, Jiang JD, Kong WJ. Antioxidant and antiinflammatory activities of berberine in the treatment of diabetes mellitus. *Evid Based Complement Alternat Med* 2014; 2014: 289264–289276.
- [44] Bergman RN, Finegood DT, Kahn SE. The evolution of β -cell dysfunction and insulin resistance in type 2 diabetes. *Eur J Clin Invest* 2002; 32 (Suppl.): 35–45.
- [45] Firouzi S, Malekahmadi M, Ghayour-Mobarhan M, Ferns G, Rahimi HR. Barberry in the treatment of obesity and metabolic syndrome: possible mechanisms of action. *Diabetes Metab Syndr Obes* 2018; 11: 699–705.
- [46] Pérez-Rubio KG, González-Ortiz M, Martínez-Abundis E, Robles-Cervantes JA, Espinel-Bermúdez MC. Effect of berberine administration on metabolic syndrome, insulin sensitivity, and insulin secretion. *Metab Syndr Relat Disord* 2013; 11: 366–369.
- [47] Ashraf H, Heidari R, Nejati V, Ilkhanipoor M. [Preventive effect of berberis integerrima on the serum levels of glucose and lipids in streptozotocin (stz)-induced diabetes in rats]. J Fasa Univ Med Sci 2012; 2: 148–155. (in Persian)